

(a)



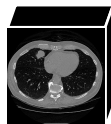

Anatomy Node Abnormality

Question: What are the abnormalities in the right lung?

<GT>: **phantom tumor**; <HuatuoGPT-Vision>: Atelectasis, nodules; <HLIP>: Nodules; <ASAP (Ours)>: **Tumor, suspicious density**



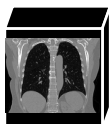

Location

Question: Where is the calcific nodules located in the image?

<GT>: **lung / lung / left lung**; <HuatuoGPT-Vision>: Lung; <HLIP>: Lung/lung/lung; <ASAP (Ours)>: **Lung/lung/left lung upper lobe**



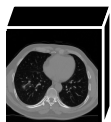

Size

Question: What is the approximate size of the nodule in the lung?

<GT>: **5x3 mm**; <HuatuoGPT-Vision>: 12.5 mm; <HLIP>: 7x6 mm; <ASAP (Ours)>: **5x3 mm**



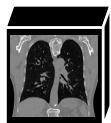

Presence

Question: Is there any sign of hiatal hernia in the esophagus?

<GT>: **yes**; <HuatuoGPT-Vision>: No; <HLIP>: Yes; <ASAP (Ours)>: **Yes**

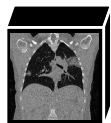

Disorder

Question: What are the abnormalities in the scan?

<GT>: **covid-19 pneumonia**; <HuatuoGPT-Vision>: Pneumothorax, pleural effusion; <HLIP>: Covid-19 pneumonia, hepatosteatosi; <ASAP (Ours)>: **Covid pneumonia**

(b)



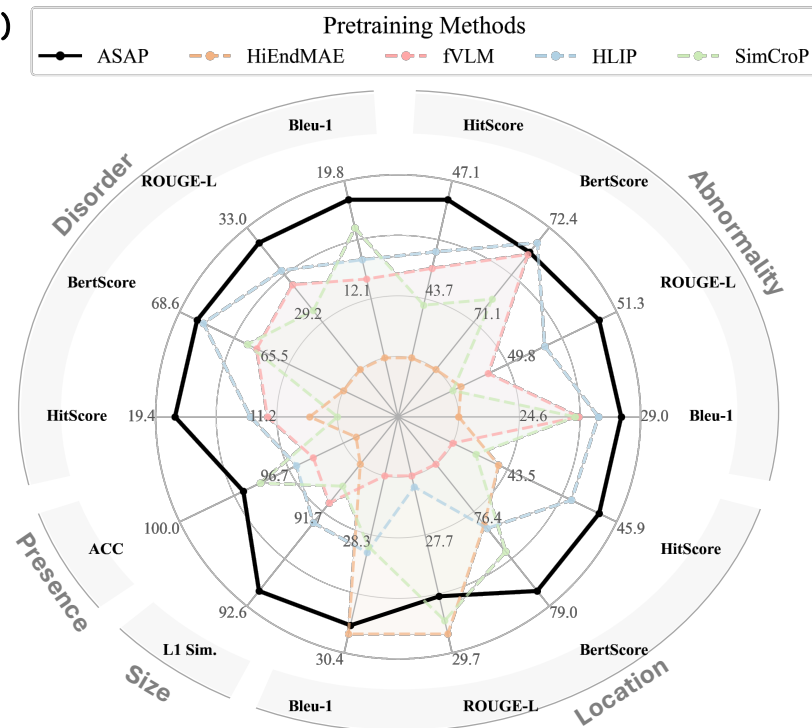

(c)

