Strong

Strong+Weak

GT



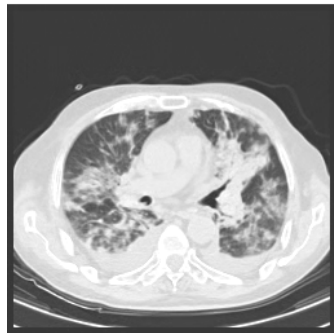

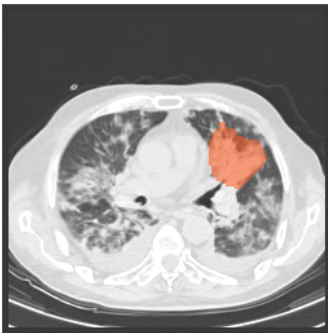

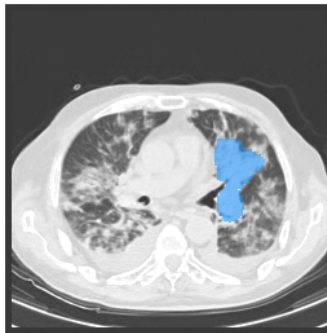

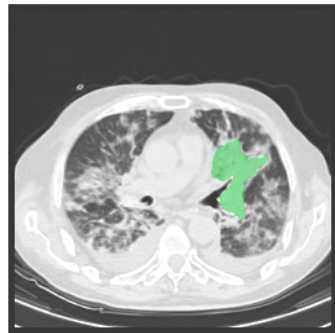

Irregularly bordered mass in the medial aspect of the left upper lobe



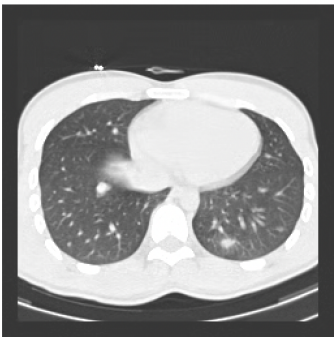

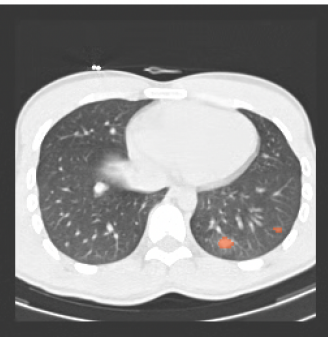

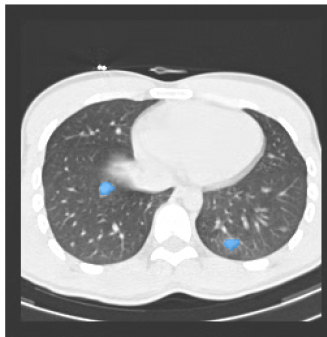

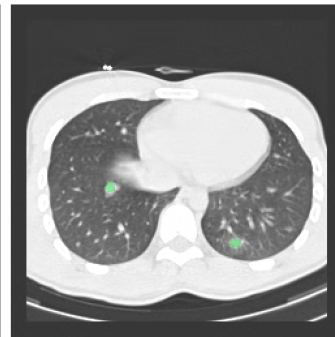

Nodules in both lungs, the largest measuring approximately 10 mm in diameter in the lower lobe