Strong

Strong+Weak

GT



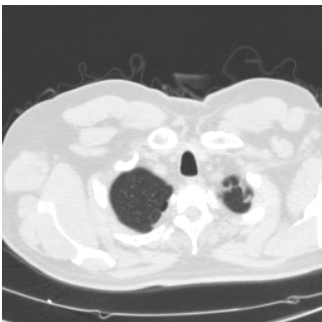

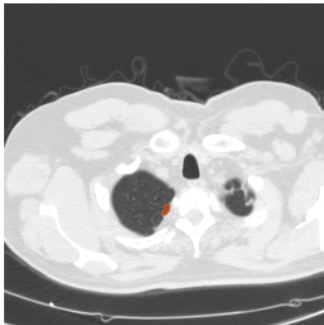

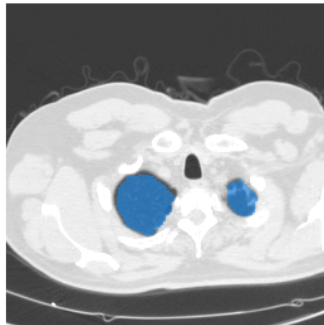

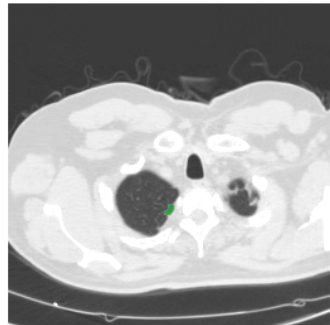

Paraseptal emphysematous changes in the upper lobes of both lungs



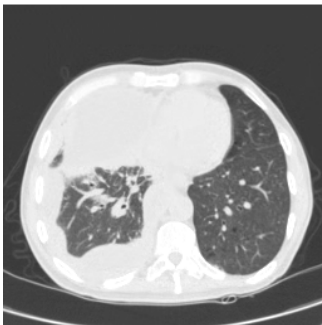

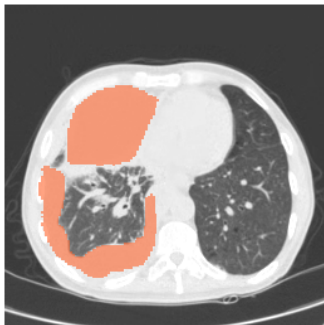

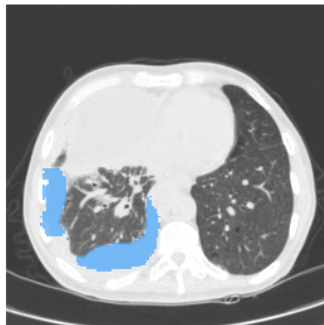

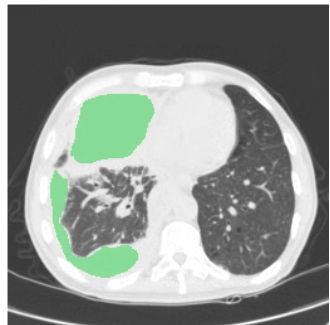

Located pleural effusions measuring up to 5.3 cm in thickness between the pleural layers on the right