Strong Supervision



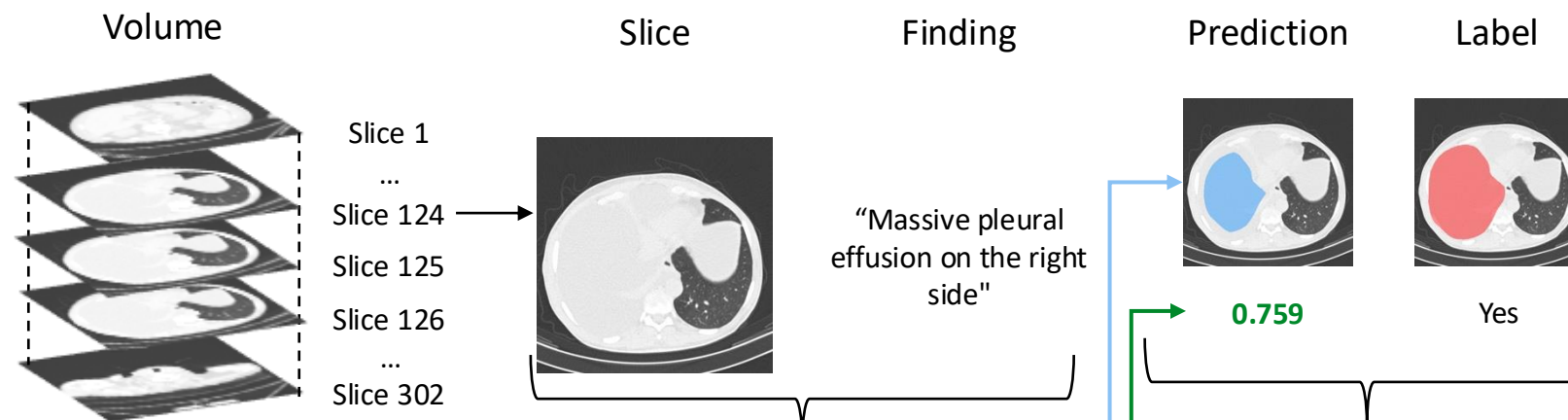

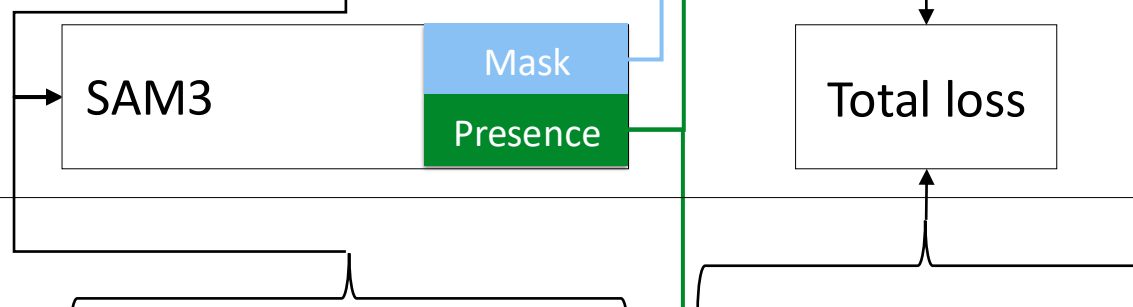

Weak Supervision

Report

...

A spiculated contoured mass with an anterior-posterior and transverse diameter of approximately 30x25mm is observed in its widest part (series 2, section 206) in the lingular segment of the left lung upper lobe.

...

